

# Cardiology and Angiology: An International Journal

Volume 12, Issue 4, Page 144-153, 2023; Article no.CA.102014 ISSN: 2347-520X, NLM ID: 101658392

# AA Amyloidosis Secondary to Horton's Disease Complicated by Pulmonary Fibrosis: A Very Challenging Diagnosis and Therapy

M. Njie <sup>a\*</sup>, P. M. Mulendelé <sup>a</sup>, O. Mokni <sup>b</sup>, M. Sidi Boutar <sup>a</sup>, M. Haboub <sup>a,c++</sup>, S. Arous <sup>a,c++</sup>, M. Ghali Benouna <sup>a,c++</sup>, A. Drighil <sup>a,c++</sup>, L. Azzouzi <sup>a,c++</sup> and R. Habbal <sup>a,c++</sup>

<sup>a</sup> Department of Cardiology P37, Ibn Rochd University Hospital, Casablanca, Morocco.
<sup>b</sup> Department of Cardiology, PH, CH Jacques Monod, Normandie, France.
<sup>c</sup> Department of Cardiology, Faculty of Medicine and Pharmacy, Hassan II University of Casablanca, Casablanca, Morocco.

#### Authors' contributions

This work was carried out in collaboration among all authors. All authors read and approved the final manuscript.

## Article Information

DOI: 10.9734/CA/2023/v12i4353

## **Open Peer Review History:**

This journal follows the Advanced Open Peer Review policy. Identity of the Reviewers, Editor(s) and additional Reviewers, peer review comments, different versions of the manuscript, comments of the editors, etc are available here:

<a href="https://www.sdiarticle5.com/review-history/102014">https://www.sdiarticle5.com/review-history/102014</a>

Received: 21/04/2023 Accepted: 23/06/2023 Published: 03/07/2023

Case Study

# **ABSTRACT**

AA amyloidosis is a classic and serious complication of many chronic inflammatory processes, whether of infectious, autoimmune, or neoplastic origin. It is frequently complicated by kidney damage, often in the form of a nephrotic syndrome. Giant cell arteritis is a common inflammatory arteritis in the elderly; however, it rarely causes AA amyloidosis. We report a rare case of Horton disease causing AA amyloidosis in an elderly patient with history of myopericarditis and repeated

<sup>++</sup> Professor;

<sup>\*</sup>Corresponding author: E-mail: malick1njie@hotmail.com;

episodes of congestive heart failure. Patient was treated initially with dual therapy based on corticosteroids and anti TNF therapy (Tocilizumab) associated with heart failure therapy recommended by the European society of cardiology (ESC 2021 guidelines on Heart Failure). The initial outcome was favorable but later complicated by the involvement of the lungs; pulmonary fibrosis, responsible for repeated episodes of pleural effusion non controlled in spite of high dose of loop diuretics and repeated pleural punction. Patient died shortly after her second hospitalization due to respiratory insufficiency.

Keywords: Horton disease; AA amyloidosis; pulmonary fibrosis; Cardiac MRI; corticosteroids and Tocilizumab.

## **ABBREVIATIONS**

Aaam : AA Amyloidosis IL : Nterleukin

MRI : Magnetic Resonance Imaging
NYHA : New York Heart Association
NT Pro-NBP : N-Terminal Pro B-Type Natri-

uretic Peptide

TNF : Tumor Necrosis Factor S8 : 8<sup>th</sup> Segment of the Left Lung

#### 1. INTRODUCTION

Horton's disease is an inflammatory gigantocellular arteritis, selectively affecting the large arteries, and in particular the branches of the external carotid artery. Arterial involvement can affect other trunks and be expressed by variable symptomatology depending on the territories concerned [1]. AA amyloidosis is a classic and serious complication of many chronic inflammatory processes, whether of infectious, autoimmune, or neoplastic origin. It is frequently complicated by kidney damage, often in the form of a nephrotic syndrome. Giant cell arteritis is a inflammatory arteritis common in subjects; however, it rarely causes amyloidosis [2]. We report a rare case of gigantoinflammatory arteritis causing amyloidosis in a 73-year-old elderly subject complicated by the onset of pulmonary fibrosis whose therapeutic management was very challenging.

# 2. CASE REPORT

73-year-old elderly female patient was brought by non-medical rescuers to the emergency department for worsening dyspnea that had been evolving for 2 weeks without sudden chest pain. Noted that the patient had two repeated episodes of congestive heart failure with preserved ejection fraction requiring hospitalization. The first of which, myopericarditis (involved in the median and basal segments of the heart walls

pericardial effusion) associated with confirmed by cardiac MRI which was treated by medical therapy including beta-blockers (bisoprolol), angiotensin converting enzyme inhibitor (Ramipril) and furosemide with a good clinical outcome. Five months later, the patient was re-hospitalized for suspected Horton's disease in front of clinical symptoms of clustered headaches radiating to the jaw (jaw claudication) dizziness without loss of vision or odynophagia, not relieved by usual analgesia associated with congestive heart failure whose decompensating factor was an acute bacterial pneumopathy. A biopsy of the temporal artery was done revealed an inflammatory arteritis with giant cells (Fig. 1.) for which the patient was put on corticosteroid therapy alone with a marked improvement and in view of the difficulty in the dose of corticosteroids: a combination therapy, immunotherapy (anti-TNF Tocilizumab (ROACTEMRA) therapy) with associated with corticosteroid therapy was initiated in the patient with regression of symptoms allowing the diagnosis of Hortons disease to be retained.

This time, the patient was hospitalized for an attack of predominantly left-sided heart failure with NYHA stage III dyspnea, 85% desaturation on room air without signs of peripheral hypoperfusion. Cardiorespiratory examination found bilateral crackles symmetry at midpulmonary fields, left basal predominantly fluid effusion syndrome, slight tachycardia at 110 beats par minutes (bpm) with a decline in general Electrocardiogram condition. performed objectified a regular sinus rhythm at 100 bpm with biphasic T waves in the lower lateral peripheral leads in changed compared to her previous electrocardiogram (Fig. 2).

The result of the transthoracic echocardiography was surprising with an aspect of a strong hypertrophic heart disease probably amyloid origin in front of a significant myocardial hypertrophy with a predominance location on the

inter ventricular septum measuring 15mm wide with systolic dysfunction of the left ventricle. A hypertrophy of the interatrial septum measuring 11mm wide, moderate thickness of the heart valves; mitral and tricuspid valve, restrictive

mitral flow with moderate mitral insufficiency, minimal pericardial effusion on lateral wall of the right atrium (Figs. 3 and 4) irrelevant to the echocardiography findings during his first hospitalization.

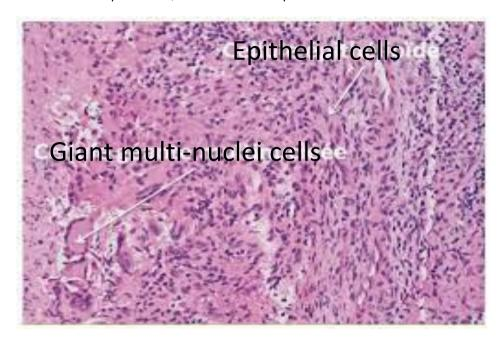

Fig. 1. Histology findings after biopsy of the right temporal artery: Transverse cut section: Showing giants multi-nuclei cells

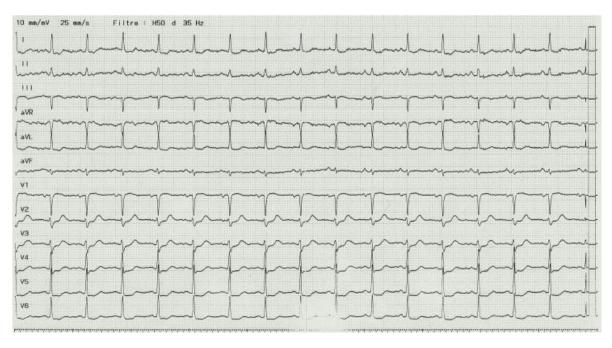

Fig. 2. Electrocardiogram: Sinus tachycardia at 110 bpm with biphasic T waves in lower lateral peripheral leads

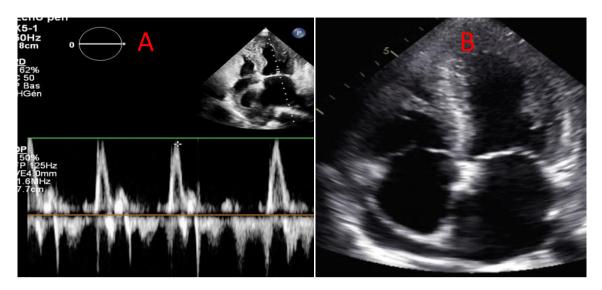

Fig. 3. Trans thoracic echocardiography (TTE): A – Continuous wave Doppler at the jonction of the mitral valve showing a restrictive mitral flow. B-4 chambers apical view showing minimal pericardial effusion of the lateral wall of the right atrium

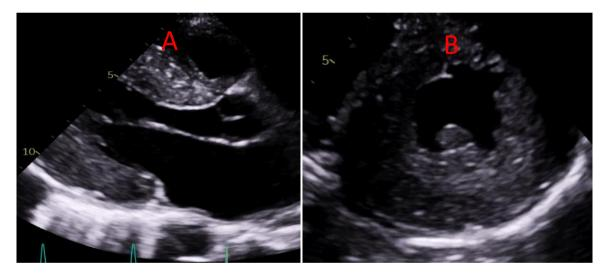

Fig. 4. TTE: A- Parasternal long axis view showing hypertrophy of the left ventricular with a septum measuring 15mm. B-Short axis view showing a global hypertrophy of the left ventricle

The initial NT pro BNP enzyme level was high at 22,000 ng/l with a negative C-reactive protein level and moderate renal failure with creatinine at 110umol/l, eGFR (estimated glomeruli function) of 45ml/min, negative urine analysis. Patient put on furosemide (Lasilix 125mg/24hr) in IVS with oxygen therapy under 4 liters of oxygen goggles. The diagnostic and etiological confirmation of cardiac amyloidosis was completed electrophoresis of serum proteins by venous samples which objectified drop а immunoglobins. Bone scintigraphy was not in favor of transthyretin amyloidosis with a semiquantitative visual score of zero. Cardiac MRI confirms the diagnosis of cardiac amyloidosis,

showing late diffuse epicardial enhancement and onset of myocardial fibrosis (Figs. 5 and 6).

Up to this point, AA amyloidosis secondary to her autoimmune vasculitis (Horton's disease) was suspected. The treatment was reinforced by injectable corticosteroid therapy, Methylprednisolone (solumedrol) 60mg par day intravenously for 10 days before dose regression while maintaining her dual therapy as background treatment for Horton's disease. At the initiation of the recess treatment, the patient was orthopnea with significant respiratory discomfort. A chest x-ray performed on the patient showed a bilateral pleural effusion of

great abundance on the left-side, (Fig. 7A) punctured with removal of 750ml of clear liquid without post puncture complication probably of hemodynamic origin for which loop diuretics were increased to 500mg/24hr in electric syringe. A second pleural puncture on the right side with the removal of 650ml of clear liquid was carried out in front of the non-improvement of the respiratory difficulty in the patient. A favorable evolution was observed with regression of the NT pro BNP enzyme levels to 14000 ng/l versus 22000 ng/l initially as well as regression of the pleural effusion confirmed on the control chest X-ray (Fig. 7B).

A chest CT angiography was performed to look for secondary pulmonary involvement of AA amyloidosis which showed resorption of the posterior pleural effusion with persistence of a left postero-basal effusion blade estimated at 34 mm (versus 47 mm), stability of the mediastinal adenomegaly, diffuse and bilateral reticulation with images of thickening of the inter intra lobular septa at the level of the upper lobes with peribronchial right hilar thickening. Thickening of the interlobular septa in the bilateral antero-basal and next to left S8 (related to an early fibrosis) compared to the pulmonary CT angiography performed 2 months previously (Fig. 8).

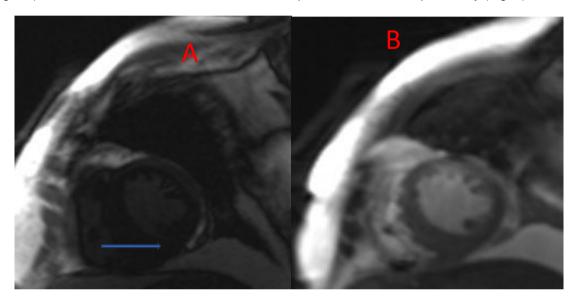

Fig. 5. Cardiac MRI: A- T2 hypersignal showing late diffuse epicardial enhancement and onset of myocardial fibrosis (blue arrow).B- Hypertrophy of the left ventricule

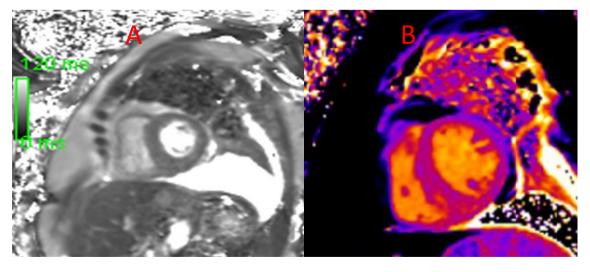

Fig. 6. Cardiac MRI: A- T2 mapping: showing hypertrophy of the left ventricule and diffuse epicardial fibrosis. B- T1 mapping showing hypertrophy of the left ventricule more important at the septum with diminution godalinium due to fibrosis developpment en favor of amyloidosis

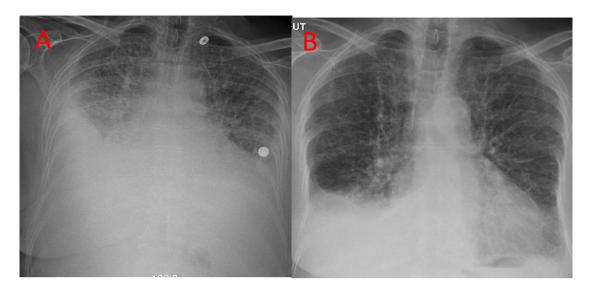

Fig. 7. Chest X-ray: A- showing bilateral pleural effusion more important on the left lung associated with interstitial syndrome. B-Regression of pleural effusion after punction with removal of 750ml on the left pleural space and 650ml on the right pleural space respectively

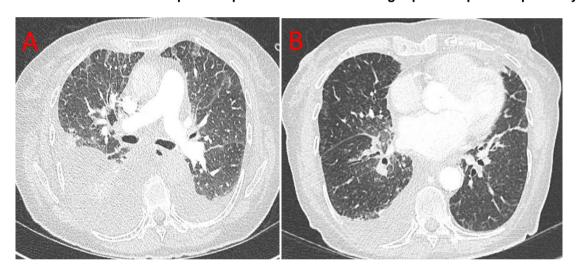

Fig. 8. Computed tomography chest scan (CT scan): A- Before pleural punction, showing abundant bilateral pleural effusion and alveolo-interstitial syndrome with thickening interlobular septa (lung fibrosis) and adenomegaly. B- After pleural punction, showing regressed pleural effusion and stabilized mediastinal adenomegaly

Faced with this marked clinico-biological improvement, a biopsy of the accessory salivary glands performed and research of "Bences Jones" proteins bγ urinary protein electrophoresis was negative which finally affirmed our diagnosis of AA amyloidosis. The etiological treatment of AA amyloidosis, which is Horton's disease was maintained, by bolus corticosteroid therapy (60mg per day for 7 days then oral therapy) associated with basic of Tocilizumab (ROACTEMRA treatment 162mg/0,9ml, subcutaneous injection pen), one injection per week plus prednisolone 5mg per

day. The evolution was spectacular with complete weaning of the patient from oxygen with a good hemodynamic state. A close consultation every 2 weeks for the first 2 months then spaced was programmed for better control of her disease and optimization of treatment of heart failure. One of the challenges that we faced in the patient was the difficulty of lowering the dose of furosemide due pulmonary involvement of the disease. The haptoglobin assay was negative discharge, which was our reference marker for inflammation.

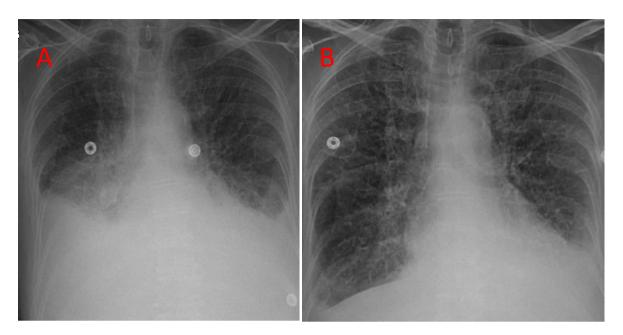

Fig. 9 chest X-ray: A- showing recurrent moderate to abundant pleural effusion of the right lung. B- showing regressed pleural effusion post pleural punction with persistent interstitial lung syndrome

2 months after discharge, the patient reconsulted for progressively worsening dyspnea. The chest X-ray of which showed a very abundant pleural effusion on the right-side with withdrawal of 1400ml of serous fluid by pleural punction (Fig. 9).

The patient was put on loop diuretics (furosemide 500mg/24hr IV by electrical syringe). A clear and initial improvement observed, the control chest X-ray showed fibrotic infiltrates of the bronchi and septa. Patient died 48 hours later due to respiratory insufficiency complicated by congestive heart failure due to rapid residual of pleural effusion in spite repeated pleural punction.

# 3. DISCUSSION

AA amyloidosis (AAAm) is a rare disease, the incidence of which is estimated at approximately 1 to 2 cases per million inhabitants per year, according to certain European studies [3]. It is a pathology that can occur during various chronic inflammatory processes, of which inflammatory rheumatism, chronic infections, autoinflammatory diseases, and Crohn's disease are the most frequent causes [4]. During these diseases, the continual secretion of pro-inflammatory cytokines (in particular:  $TNF\alpha$ , IL-1, IL-6, etc.) is at the origin of a stimulation of the synthesis, mainly

hepatic, of serum amyloid A (SAA), one of the proteins involved in the inflammatory response. Amyloid protein form deposits adopting a  $\beta$ -folded, congophilic structure, which are associated, as in any form of amyloidosis, with the P component and the matrix glycosaminoglycans. These amyloid deposits can occur in many organs (kidneys, liver, spleen, digestive tract, heart, adrenals, etc.), within which the parenchymes will then be disorganized, thus leading to a functional deficit [5].

amyloidosis is a serious complication associated with various inflammatory disorders Vasculitis, autoimmune chronic an inflammatory disease, is characterized elevated levels of acute phase proteins, including SAA and CRP, similar to other inflammatory disorders [7.8]. We described an elderly patient with Horton disease with repeated episodes of congestive heart failure secondary amyloidosis almost simultaneously with temporal arteritis. In the present case, persistent vascular inflammations caused by Horton disease for five regarded months was as the primary inflammatory focus for AA amyloidosis. After intensive workup, cardiac MRI amyloidosis with the exclusion of another types of amyloidosis with the lack of possibility to do myocardial biopsy due to patient's condition. We concluded that the repeated episodes of congestive heart failure and the presence of Horton disease was caused by cardiac AA amyloidosis secondary to temporal arteritis (Horton disease). The most frequent clinical manifestations of AA amyloidosis are renal dysfunction and proteinuria [9]. However, AA amyloidosis induced by Horton disease is a rare entity and only few cases are reported [1,6]. Thus, it is important the carry out exhaustive cardiac and extra cardiac screening for AA amyloid deposits [10]. In our case patient had a moderate renal failure due to cardio-renal syndrome type 1 frequent in heart failure patient with systolic dysfunction under loop diuretics.

The severity and durations of the primary inflammatory diseases may contribute to the development of AA amyloidosis [11]. In the present case, patient was stabilized on her symptoms of Horton disease with combined therapy of corticosteroid and Tocilizumab (TCZ) but not on the inflammatory level of the disease. Thus, controlling certain inflammatory markers such as haptoglobin was crucial compared to CRP which can be falsely negative during TCZ treatment [12]. The durations between clinical manifestations of AA amyloidosis and the underlying inflammatory diseases can vary [13]. Studies investigating AA amyloidosis in RA patients reported that the period of latency between the onset of rheumatoid arteritis and AA amyloidosis are17-26 years [14]. Our case of AA amyloidosis which was almost simultaneously complicated with the new onset on temporal arteritis; Horton disease (approximately five months).

Positive histology is required for the diagnosis of amyloidosis, but a negative result does not exclude the presence of amyloidosis. In general, histology is a very poor method to establish the extent or distribution of amyloid, as deposits can be patchy [10,15]. In our case cardiac MRI affirmed the diagnosis as myocardial biopsy was not carried out due to patient condition.

Organ involvement and staging of AA amyloidosis should be established to design the treatment plan. For cardiac function, evaluation should include an echocardiogram with an assessment of strain, NT-pro BNP, troponins, ECG, Holter ECG, and cardiac MRI should be solicited and for kidney function, evaluation 24-hour urinary protein and eGFR are needed. Liver function tests and imaging (ultrasound (US), MRI, or CT scan) can help with hepatic function assessment [16]. In our case, pulmonary fibrosis

started developing in spite of re enforced treatment of Horton disease aggravating respiratory function due to repeated pleural effusion non controlled by high dose loop diuretics.

The mainstay of temporal arteritis (Horton disease) treatment is glucocorticoid therapy [16]. However, the Giant-Cell Arteritis Actemra (GiACTA) trial showed that tocilizumab (TCZ) greatly increased the rate of sustained remission of giant cell arteritis [17]. The ability of tocilizumab to improve AA amyloidosis complicated with RA has already been reported in a case-control study [18] as well as in Horton disease [1]. In our case, clinical symptom like dyspnea was persistent due to lungs involvement whereas Horton disease was controlled. Thus, explaining pejorative prognosis in our patient raising the guestion: if Horton disease was lately diagnosed due to masked symptoms congestive heart failure initially with conserved systolic function or other causes as her medical history noted a myopericarditis of which its etiology was not elucidated. It has been reported that Horton disease could be responsible to CD4+-rich lymphocyte alveolitis [19] causing dyspnea and pleural effusion. In our case both mechanism; pulmonary infiltration by amyloidosis and Horton disease could be responsible for patient respiratory symptoms.

It's known that congestive heart failure accounts for the death of about 40% of patients that have primary systemic amyloidosis [20]. Further studies in the near should be conducted to evaluate the efficacity of TCZ in AAAm secondary to Horton disease and the interest of other therapeutic classes; anti-IL 1 therapy, anti-T-cell therapy in stabilizing amyloid deposit.

## 4. CONCLUSION

In conclusion, we described a temporal arteritis patient with refractory congestive heart failure due to high probable of AA amyloidosis. The present case suggests that refractory congestive heart failure and Horton disease was a consequence of AA amyloidosis. Although the underlying mechanisms for the rapid occurrence of this rare association between Horton disease and amyloidosis remain unclear. AA amyloidosis remains a life-threatening disease, with an unmet need for prevention and effective treatment, thus, amyloidosis treatment of involves multidisciplinary approach. Depending on the disease severity and the organs affected a

clinical hematologist, cardiologist, nephrologist, pathologist, or other subspecialty specialists can be involved.

## **CONSENT**

As per international standard or university standard, patient(s) written consent has been collected and preserved by the author(s).

## ETHICAL APPROVAL

As per international standard or university standard written ethical approval has been collected and preserved by the author(s).

## **COMPETING INTERESTS**

Authors have declared that no competing interests exist.

## **REFERENCES**

- Ammouri W, Tassine H, Maghraoui A, Khibri H, Maamar M, Tazi Mezalek Z, Harmouche H, Adnaoui M. Amylose AA compliquant une maladie d'Horton traitée avec succès par du tocilizumab. Revmed. 2019:10:150
- 2. Hamelin JP, Cardon G, Reberolle M, Moulonguet F, Neugebauer Y, Raybaud G, Gnemmi V, Hachulla E. Giant cell aortitis complicated by AA amyloidosis diagnosed with imaging techniques: Report of a case. Revmed. 2016;03:009.
- 3. Bienvenu B, et al. Groupe d'étude français des artérites des gros vaisseaux (GEFA)", under the aegis of the "Filièredes maladies auto-immunes et auto-inflammatoires rares (FAI (2)R)". Management of giant cellarteritis: recommendations of the French Study Group for Large Vessel Vasculitis (GEFA). Rev Med Interne; 2016.
- 4. Agard C, et al. Abdominal aortic involvement in active giant cell (temporal) arteritis: a study of 20 patients by Doppler ultrasonography and computed tomographic angiography. Presse Med; 2009
- 5. Mekinian A, et al. Usefulness of imaging in large vessel vasculitis. Rev Med Interne; 2016.
- Shuhei Yoshida, Haruki Matsumoto, Jumpei Temmoku, Norshalena Shakespear, Yuichiro Kiko, Kentaro Kikuchi, Yuya Sumichika, Kenji Saito,

- Yuya Fujita, Naoki Matsuoka, Tomoyuki Asano, Shuzo Sato, Eiji Suzuki, Hiroshi Watanabe, Hiromasa Ohira3 and Kiyoshi Migita. Case report: Rapid development of amyloid A amyloidosis in temporal arteritis with SAA1.3 allele; An unusual case of intestinal amyloidosis secondary to temporal arteritis. Front Immunol. 2023; 21:1144397.
- 7. Gillmore JD, Lovat LB, Persey MR, Pepys MB, Hawkins PN. Amyloid load and clinical outcome in AA amyloidosis in relation to circulating concentration of serum amyloid a protein. Lancet. 2001;358:24–9.
- 8. Delplanque M, Pouchot J, Ducharme Bénard S, Fautrel BJ, Benyamine A, Daniel L, Gendre T, Grateau G, Georgin-Lavialle S. AA amyloidosis secondary to adult-onset Still's disease: About 19 cases. Semarthrit. 2019:50:156-165.
- Lachmann HJ, Goodman HJ, Gilbertson JA, Gallimore JR, Sabin CA, Gillmore JD, et al. Natural history and outcome in systemic AA amyloidosis. N Engl J Med. 2007;356:2361–71.
- Riccardo Papa, Helen J. Lachmann. Secondary, AA, Amyloidosis. Rheum Dis Clin N Am. 2018;04:006.
- Baba S, Masago SA, Takahashi T, Kasama T, Sugimura H, Tsugane S, et al. A novel allelic variant of serum amyloid a, SAA1 gamma: Genomic evidence, evolution, frequency, and implication as a risk factor for reactive systemic AAamyloidosis. Hum Mol Genet. 1995;4 :1083-7.
- Lyons HS, Quick V, Sinclair AJ, Nagaraju S, Mollan SP. A new era for giant cell arteritis. Eye. 2020;34:1013–1026.
- Lachmann HJ, Goodman HJ, Gilbertson JA, Gallimore JR, Sabin CA, Gillmore JD, et al. Natural history and outcome in systemic AA amyloidosis. N Engl J Med. 2007;356:2361–71.
- Pamuk ON, Donmez S, Pamuk GE, Puyan FO, Keystone EC. Turkish experience in rheumatoid arthritis patients with clinical apparent amyloid deposition. Amyloid. 2013;20:245–50.
- Giant cell arteritis "causing" AAamyloidosis with rapid renal failure. Strasser F, Hailemariam S, Weinreich T, Speich R, Salomon F.Schweiz Med Wochenschr. 2000;130:1606-9.
- Proven A, Gabriel SE, Orces C, O'Fallon WM, Hunder GG. Glucocorticoid therapy in giant cell arteritis: Duration and adverse

- outcomes. Arthritis Rheum. 2003;49: 703–8.
- 17. Stone JH, Tuckwell K, Dimonaco S, Klearman M, Aringer M, Blockmans D, et al. Trial of tocilizumab in giant-cell arteritis. N Engl J Med. 2017;377:317–28
- Okuda Y, Ohnishi M, Matoba K, Jouyama K, Yamada A, Sawada N, et al. Comparison of the clinical utility of tocilizumab and anti-TNF therapy in AA
- amyloidosis complicating rheumatic diseases. Mod Rheumatol. 2014;24:137–43.
- Madiha Mahfoudhi, Habiba Mamlouk, Sami Turki, Adel Kheder. Maladie de Horton révélée par une dyspnée. Pamj. 2015;20:465.
- Desai HV, Aronow WS, Peterson SJ, Frishman WH. Cardiac amyloidosis: Approaches to diagnosis and management. Cardiol Rev. 2010;18:1-11.

© 2023 Njie et al.; This is an Open Access article distributed under the terms of the Creative Commons Attribution License (http://creativecommons.org/licenses/by/4.0), which permits unrestricted use, distribution, and reproduction in any medium, provided the original work is properly cited.

Peer-review history:
The peer review history for this paper can be accessed here:
https://www.sdiarticle5.com/review-history/102014